Surgery Section

Ball in Right Atrium Cavity: What is your Diagnosis?

ANSUL KUMAR¹, ARPITA RAI²

A 28-year-old female presented with dyspnea on exertion for the last three years. Clinical examination showed presence of systolic murmur over 2nd intercostal space radiating to ipsilateral axilla. Trans-Oesophageal Echocardiography (TTE) revealed enlarged Right Atrium (RA), Right Ventricle (RV) and Left Atrium (LA). TTE also showed presentation of a ball in the right atrial cavity [Table/Fig-1], along with normal bilateral ventricular function and left to right shunt [Table/Fig-2].

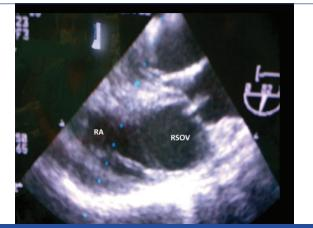

[Table/Fig-1]: Transesophageal Echocardiography (TEE) showing ball in RA. RA: Right atrium, RSOV: Ruptures sinus of valsalva

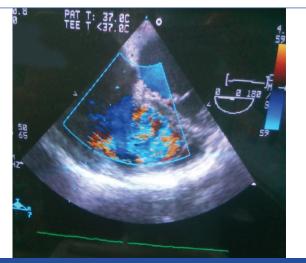

[Table/Fig-2]: TEE showing left to right shunt from right coronary sinus to right atrium.

Cardiac catheterization study confirmed Rupture Sinus of Valsalva (RSOV) arising from right coronary sinus and projecting to right atrium with oxygen step-up in RA. Intraoperatively the enlarged, globular mass seen in RA [Table/Fig-3] was plicated and Poly Tetra Flouro Ethylene (PTFE) patch closure of aortic end of the sinus was performed.

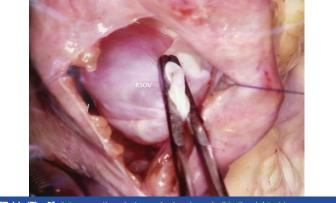

[Table/Fig-3]: Intraoperative photograph showing a ball in the right atrium

Ruptured sinus of valsalva aneurysm, a rare but well-recognised clinical entity, is invariably a form of left-to-right shunt due to rupture into right-sided chambers. This condition is found more commonly in Asians than western population [1]. Recently, Xin-Jin L et al., have proposed a modified Sakakibara classification system for RSOV aneurysm according to the site of rupture [2]. Surgical closure is the backbone of therapy for RSOV and has operative mortality of <5 % [3]. Transcatheter closure has been proposed as a safe and effective alternative to traditional surgical correction in selected cases [4,5].

REFERENCES

- Chu SH, Hung CR, How SS, Chang H, Wang SS, Tsai CH, et al. Ruptured aneurysms of the sinus of Valsalva in Oriental patients. J Thorac Cardiovasc Surg. 1990;99:288-98.
- [2] Xin-Jin L, Xuan L, Bo P, Hong-Wei G, Wei W, Shou-Jun L, Sheng-Shou H. Modified sakakibara classification system for ruptured sinus of valsalva aneurysm. J Thorac Cardiovasc Surg. 2013;146(4):874-78.
- [3] van Son JA, Danielson GK, Schaff HV, Orszulak TA, Edwards WD, Seward JB. Long-term outcome of surgical repair of ruptured sinus of Valsalva aneurysm. Circulation. 1994;90(5 Pt 2):II20-29.
- [4] Kerkar PG. Ruptured sinus of Valsalva aneurysm: Yet another hole to plug! Annals of Pediatric Cardiology. 2009;2(1):83-84.
- [5] Zhong L, Tong SF, Zhang Q, Zhang ZH, Yao Q, Li YH, et al. Clinical efficacy and safety of transcatheter closure of ruptured sinus of Valsalva aneurysm. Catheter Cardiovasc Interv. 2014;84:1184-89.

PARTICULARS OF CONTRIBUTORS:

- 1. Assistant Professor, Department of Cardiothoracic and Vascular Surgery, Rajendra Institute of Medical Sciences, Ranchi, Jharkhand, India.
- 2. Assistant Professor, Department of Oral Medicine and Radiology, Jamia Millia Islamia, New Delhi, Delhi, India.

NAME, ADDRESS, E-MAIL ID OF THE CORRESPONDING AUTHOR: Dr. Ansul Kumar,

Assistant Professor, Department of Cardiothoracic and Vascular Surgery, RIMS, Ranchi-834009, Jharkhand, India. E-mail: docansul@gmail.com

FINANCIAL OR OTHER COMPETING INTERESTS: None.

Date of Submission: Sep 16, 2017 Date of Peer Review: Nov 25, 2017 Date of Acceptance: Nov 27, 2017 Date of Publishing: Nov 01, 2018